skin structure (inflated)



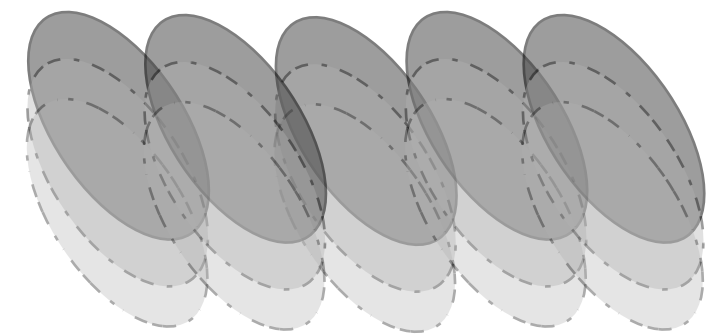

skin structure (deflated)



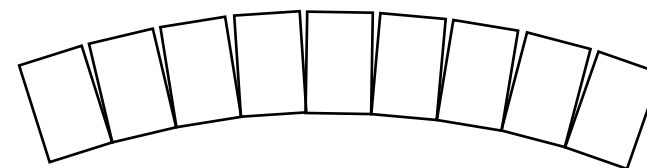

spinal chord (deflated)



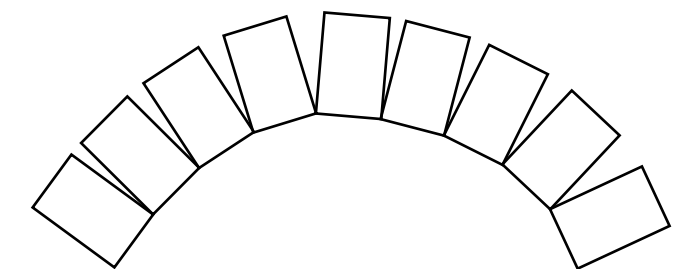

spinal chord (inflated)